

Research Journal of Pharmaceutical, Biological and Chemical Sciences

Primary Laryngeal Amyloidosis: A Case Report.

Siddharth Tewari^{1*}, and Mary Mathew².

¹Undergraduate Student (3rd year MBBS), Kasturba Medical College, Manipal University, Manipal -576104. ²Department of Pathology, Kasturba Medical College, Manipal University, Manipal-576104.

ABSTRACT

Primary laryngeal amyloidosis is a rare entity, but is the commonest site for deposits of amyloid in head and neck. A 59 years old healthy adult, a known case of allergic rhinosinusitis and chronic proximal nocturnal dyspnea came to the hospital with complaint of hoarseness of voice for the past 3 months. On examination the posterior pharyngeal wall appeared granular. Indirect laryngoscopy revealed edematous ventricular bands (Right< Left) .Mobility of vocal cords was not affected. A proliferative growth was noticed to be arising from the anterior 2/3rd of the left vocal cord. A biopsy of the lesion was taken that showed no evidence of malignancy of larynx. Two weeks later, the patient underwent repeat biopsy from left false cord growth under general anesthesia. Histopathological examination revealed amyloidosis in left false cord. Clinical presentation of the laryngeal amyloidosis often mimics neoplasm of larynx and so, a high degree of suspicion is required. Excision of the lesion with CO₂ laser is the treatment of choice.

Keywords: Larynx, Hoarseness, Amyloidosis

*Corresponding author



INTRODUCTION

Amyloidosis is the term used for a group of diseases characterized by extracellular deposition of fibrillar proteinaceous substance called amyloid having common morphological appearance, staining properties and physical structure but with variable protein composition.^[1] It may be systemic or localized which may occur in a variety of hereditary conditions. Amyloid deposits are characteristically Congo red stain positive and produces an apple-green birefringence under polarizing microscopy.^[1] Amyloid deposits in the larynx are a rare entity, and account for less than1% of benign tumors of the larynx.^[1] It was first reported by Borow in 1873.^[2] In laryngeal amyloidosis , systemic involvement is rarely seen .^[1,2] The diagnosis requires a high degree of clinical suspicion as patients usually present with complaints mimicking laryngeal neoplasms ^[2]. We present a case of primary amyloidosis of left false cord in a 59 year old male.

CASE REPORT

A 59 years old healthy adult, a known case of allergic rhinosinusitis and chronic proximal nocturnal dyspnea came to the hospital with complaint of hoarseness of voice for the past 3 months. There was no delay in onset of speech, voice fatigue, fluctuation in the quality of voice or foreign body sensation in the throat. There were no complaints of odynophagia, difficulty in breathing or noisy breathing. He was a chronic smoker but had stopped smoking 2 years prior. All laboratory investigations and urine examination were normal. On examination the posterior pharyngeal wall appeared granular. Indirect laryngoscopy revealed edematous ventricular bands (Right< Left) .Mobility of vocal cords was unaffected. A proliferative growth was noticed to be arising from the left ventricle and anterior 2/3rd of the left vocal cord. A biopsy was taken from the left vocal cord that showed no evidence of malignancy of larynx. Two weeks later, the patient underwent repeat biopsy from left false cord growth under general anaesthesia.Histopathological examination revealed amyloidosis in left false cord. This was confirmed by staining with Congo red. His post-operative stay in hospital was uneventful and on subsequent follow-up his voice had considerably improved. He continues to remain asymptomatic after 4 years.

DISCUSSION

Amyloidosis is related to the extracellular deposition in various tissues of an amorphous amyloid substance, formed from different protein precursors. It leads to tissue damage in the affected organs. It occurs more commonly in males(M:F=3:1)^[3] It can either be localised amyloidosis or systemic amyloidosis. In a study conducted by Penner *et al*, in the head and neck region ,nearly 19% of amyloid cases were observed.^[4] Amyloid deposits in the larynx are a rare entity, and account for only 0.2 and 1.2% of benign tumors of the larynx.^[6] (Table 1)

Table 1				
Sites involved in laryngeal amyloidosis				
Ventricular folds(most common)				
Laryngal venricle				
Subglottic space				
Vocal folds				
Aryepiglottic folds				
Anterior commissure				

Laryngeal amyloidosis can present with various different symptoms that include hoarseness, dyspnoea, dysphagia and stridor.^[3,4] Hoarseness is by far the most common symptom. In our literature search, we found only 2 cases with dysphagia as the presenting complaint.^[7] Our patient complained of hoarseness of voice for the past 3 months. On the basis of the presence of a proliferative growth arising from anterior 2/3rd of the left vocal cord a diagnosis of malignancy of the larynx was suspected. Any isolated lesion encountered in the larynx should be visualized by laryngoscopy and tissue biopsy should be examined under microscope. Radiological investigations should also be done. This helps to rule out malignancy. The first biopsy of left vocal cord yielded negative results. However, repeat biopsy two weeks later revealed amyloidosis of left false cord. H and E staining on light microscopy reveals structure of amyloid as an eosinophilic, amorphous, extracellular hyaline substance. (Fig 1)Congo red dye imparts a pinkish-reddish color to tissue amyloid deposits and under polarized microscopy green birefringence of stained amyloid is seen.(Fig 2) This should be distinguished from pseudoamyloid. Laryngeal amyloidosis is a localized amyloidosis that is made of AL (light chain) type amyloid. AL type of amyloid

September – October 2017 RJPBCS

Page No. 621

8(5)



is resistant to potassium permanganate while AA type amyloid dissolves in potassium permanganate. This is commonly used to differentiate the type of amyloid. ^[5] It has been shown by by electron microscopy that all types of amyloid consist of continuous, non-branching fibers(7.5-10 nm diameter). X ray crystallography and infrared spectroscopy demonstrate a characteristic cross β pleated sheet conformation. Amyloidosis should be correctly classified as it will influence the biological behavior of the lesion, and management and prognosis of the case. Isolated primary laryngeal amyloidosis will have different behavior compared to secondary amyloidosis, multiple myeloma and extramedullary plasmacytoma. Amyloid deposition can occur in neuroendocrine neoplasms also.

Different sources of amyloid have been described that include

- 1) Amyloid A in reactive amyloidosis 2) Immunoglobulin light chains
- 3) Hemodialysis-associated amyloid 4) Transthyretin type in familial or senile amyloid

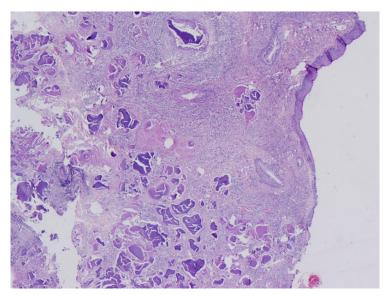

Figure 1: Amyloid appears as an amorphous eosinophilic hyaline extracellular substance (H and E stain)

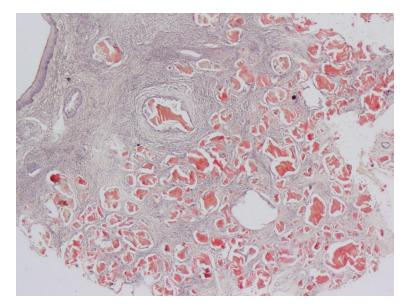

Figure 2 :Congo Red dye imparts salmon pink color to tissue amyloid deposits.

Clinical presentation of the laryngeal amyloidosis often mimics neoplasm of larynx and so, a high degree of suspicion is required.

It is not necessary to perform all the procedures and laboratory tests(Table 2)These investigative procedures can be tailored for each individual patient to help exclude systemic disease. Thus, a high disease



suspicion index followed by serum and urine electrophoresis, rectal biopsy, punch biopsy during direct laryngoscopy and MRI constitute an effective diagnostic procedure. Microlaryngoscopy with CO_2 laser is the treatment of choice.

Table 2 Clinical and Laboratory assessment to differentiate between systemic amyloidosis and isolated laryngeal amyloidosis ^[6,7,8,9]						
Radiological imaging	X-ray(especially chest) and MRI					
	Bone scan(Skeletal scintigraphy)					
	Evaluation of urinary and digestive tract					
ECG						
Endoscopic examination	of aerodigestive tract					
Clinical laboratory stud	es					
Peripheral blood smear		Complete blood count				
Liver function tests		Renal function tests				
Quantitative immunological analysis		Electrophoresis of serum and urine				
Urine examination		Bence Jones protein analysis				
Serological test for rheumatoid arthritis		Tissue biopsy [*] (as clinically indicated)				
Erythrocyte Sedimentation Rate		Bone marrow biopsy				
		nost specific site to assess systemic amyloidosis but rate. Gingival biopsy is also commonly indicated				

Congo red dye imparts a pinkish-reddish color to tissue amyloid deposits and under polarizing microscopy apple green birefringence of stained amyloid is seen. Any other differential diagnosis -except systemic amyloidosis- may be safely excluded(Table 3) if Congo red staining is positive.

Table 3							
Differential amyloidosis ^{[8,}	Diagnosis 10]	*of	isolated	laryngeal			
Laryngeal neo	plasms						
Ligneous conjunctivitis							
Lipoid Proteinosis							
Hyalinised type vocal cord nodule/polyp							
Small cell carcinoma of larynx							
Medullary thyroid carcinoma invading larynx							
*Other than o	ther causes of	^f amyloi	id				

CONCLUSION

Amyloidosis of larynx is usually seen to act as a benign disorder but can be progressive or , recurrence after treatment may be seen. To help detect any recurrence, regular follow-up and visualization with laryngoscopy is required. To control symptoms, multiple surgeries may be indicated.



REFERENCES

- Raja Salman, M. Lateef, Irfan Iqbal, Ayaz Rehman, and Mudasir ul Islam. Laryngeal Amyloidosis: A Case Report. Indian J Otolaryngol Head Neck Surg. 2011 Jan; 63(1): 85–86. doi: 10.1007/s12070-010-0066-9.
- [2] Ayşe Cefle, Ayten Yazıcı, Kazım Sepetçigil, Kürşat Yıldız. Localized vocal cord amyloidosis. Eur J Gen Med 2007; 4(1):36-38.
- [3] Passerotti GH, Caniello M, Hachiya A, Santoro PP, Imamura R, Tsuji DH. Multiple sited amyloidosis in the upper aerodigestive tract: case report and literature review. Rev Bras Otorhinolaringol 2008; 74: 462-6.
- [4] Penner CR, Muller S. Head and neck amyloidosis: a clinicopathologic study of 15 cases. Oral Oncol 2006; 42: 421-9.
- [5] Ioannis Yiotakis, Alexandros Georgolios, Alexandros Charalabopoulos, Panagiotis Hatzipantelis, Christos Golias, Konstantinos Charalabopoulos, Leonidas Manolopoulos. Primary localized laryngeal amyloidosis presenting with hoarseness and dysphagia: a case report. Journal of Medical Case Reports 2009 (3):9049 doi: 10.4076/1752-1947-3.
- [6] Lester D R Thompson, Gregory A Derringer, Bruce M Wenig M.D. Amyloidosis of the Larynx: A Clinicopathologic Study of 11 Cases. Mod Pathol 2000; 13(5):528–535.
- [7] Ryan RE Jr, Pearson BW, Weiland LH. Laryngeal amyloidosis. ORL Otorhinolaryngol Relat Spec 1977; 84: 872–877.
- [8] Graamans K, Lubsen H. Clinical implications of laryngeal amyloidosis. J Laryngol Otol 1985; 99: 617–623.
- [9] Finn DG, Farmer JC Jr. Management of amyloidosis of the larynx and trachea. Arch Otolaryngol 1982; 108: 54–56.
- [10] Kyle RA, Greipp PR. Amyloidosis (AL). Clinical and laboratory features in 229 cases. Mayo Clin Proc 1983; 58: 665–683.